

Curriculum Vitae



*Ass. dr sci.med.
Marija Jovanović,*

LIČNI PODACI

Datum rođenja  31.01.1980.

Email

 office@duoblecheck.com

Telefon +381(64) 0020061

Dr Jovanović je specijalista radiologije i doktor medicinskih nauka zaposlena u Centru za radiologiju i magnetnu rezonancu Kliničkog centra Srbije – Odsek neuroradiologija i kao klinički asistent na Katedri za radiologiju Medicinskog fakulteta Univerziteta u Beogradu. Dr Jovanović je usko specijalizovana za MR preglede centralnog nervnog sistema – mozga i kičmenog stuba.



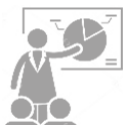

Naučni radovi

1. Jovanovic M, Selmic M, Macura D, Lavrnic S, Gavrilovic S, Dakovic M, Radenkovic S, Soldatovic I, Stosic-Opincal T, Maksimovic R. Structural and metabolic pattern classification for detection of glioblastoma recurrence and treatment-related effects. *Applied Magnetic Resonance* 2017; 48(9): 921-31.

2. Jovanovic M, Radenkovic S, Stosic-Opincal T, Lavrnica S, Gavrilovic S, Lazovic-Popovic B, Soldatovic I, Maksimovic R. Differentiation between progression and pseudoprogression by arterial spin labeling MRI in patients with glioblastoma multiforme. *J BUON* 2017; 22(4): 1061-7.
3. Ristic-Balos D, Gavrilovic S, Lavrnica S, Vasic B, Macvanski M, Damjanovic D, Stosic-Opincal T. Proton magnetic resonance spectroscopy and apparent diffusion coefficient in evaluation of solid brain lesions. *Vojnosanitetski Pregled* 2013; 70(7): 637-44.
4. Macvanski M, Ristic-Balos D, Vasic B, Lavrnica S, Gavrilovic S, Milicevic M, Milenkovic S, Stosic-Opincal T. Intracranial yolk sac tumor in an adult patient: MRI, diffusion-weighted imaging and ¹H MR spectroscopy features. *Vojnosanitetski Pregled* 2012; 69(3): 277–80.
5. Lavrnica S, Macvanski M, Ristic-Balos D, Gavrilov M, Damjanovic D, Gavrilovic S, Milicevic M, Skender-Gazibara M, Stosic-Opincal T. Papillary glioneuronal tumor: unexplored entity. *J Neurol Surg A Cent Eur Neurosurg.* 2012; 73(4):224-9.
6. Gavrilovic S, Lavrnica S, Thurnher M, Macvanski M, Grujicic D, Stosic-Opincal T. Proton MR spectroscopy and diffusion-weighted imaging of intracranial germ cell tumors: Implications for differentiation from other lesions. *European Journal of Radiology Extra* 2011; DOI: 10.1016/j.ejrex.2011.05.001